# **International Journal of Current Advanced Research**

ISSN: O: 2319-6475, ISSN: P: 2319-6505, Impact Factor: SJIF: 5.995

Available Online at www.journalijcar.org

Volume 6; Issue 11; November 2017; Page No. 7841-7850 DOI: http://dx.doi.org/10.24327/ijcar.2017.7850.1240



**Research Article** 

#### NEUROENDOCRINE TUMORS OF THE PANCREAS: DIAGNOSTIC STRATEGIES

Giovanna Dantas Fulco<sup>1</sup>., Irami Araújo-Neto<sup>2</sup>., Maria Helena Wanderley Costa Dantas<sup>3</sup>., Tarciso Bruno Montenegro Sampaio<sup>4</sup>., Amália Cinthia Meneses do Rêgo<sup>5</sup> and Irami Araújo-Filho<sup>6</sup>

<sup>1</sup>Biotechnology, Potiguar University (UnP) - Laureate International Universities - School of Health, Natal, RN, Brazil

<sup>2</sup>Medicine Course, Potiguar University (UnP) - Laureate International Universities - School of Health, Natal, RN, Brazil

<sup>3</sup>Student of Nutrition Course, Potiguar University (UnP) - Laureate International Universities - School of Health, Natal, RN, Brazil

<sup>4</sup>Department of Biology, Potiguar University (UnP) - Laureate International Universities - School of Health, Natal, RN, Brazil

<sup>5</sup>Biotechnology, Potiguar University (UnP) - Laureate International Universities - School of Health,

Natal, RN, Brazil. PhD in Health Science

<sup>6</sup>Biotechnology at Potiguar University – Laureate International Universities, Natal, Rio Grande do Norte, Brazil. Full Professor, Department of Surgery, Federal University of Rio Grande do Norte. Full Professor, Department of Surgery, Potiguar University.

PhD in Health Science

#### ARTICLE INFO

#### Article History:

Received 15<sup>th</sup> August, 2017 Received in revised form 25<sup>th</sup> September, 2017 Accepted 23<sup>rd</sup> October, 2017 Published online 28<sup>th</sup> November, 2017

#### Key words:

Neuroendocrine tumors, pancreas, biochemical markers, radiology, digestive system endoscopy, endosonography.

#### ABSTRACT

Pancreatic neuroendocrine tumors (PNETs) are rare. In patients with functional PNETs, the excess hormones produced lead to a variety of hormone-related symptoms. Nonfunctioning tumors do not produce symptom-inducing hormones. Therefore, they are often discovered at an advanced stage with large tumors and metastatic spread. PNETs have a variable appearance on computed tomography scans and magnetic resonance imaging. With most functioning PNETs, dynamic computed tomography scans and magnetic resonance imaging show well defined hypervascular small tumors. Imaging of other types of PNETs how purely cystic, complex cystic or solid tumors. Functional imaging is useful to both detect the primary lesion and stage the disease. It is also useful to select candidates for peptide receptor radiometabolic treatment. Somatostatin receptor scintigraphy is the most available functional imaging technique. The gallium 68-SST analogue positron emission tomography scan is more sensitive, and is expected to be the future of functional imaging for PNETs. FDG PET/CT scan is usefulfor poorly differentiated tumors. The sensitivity of Carbidopa-assisted<sup>18</sup> F-FDOPA PET/CT is better than somatostatin receptor scintigraphy for detecting nonfunctional PNETs. Endoscopic ultrasonography is superior to dynamic computed tomography scan to identify PNETS. Endoscopic ultrasonography-fine needle aspiration offers a high accuracy for the diagnosis of PNETs. However, tumors located in the pancreatic head and tumors with rich stromal fibrosis are associated with reduced sampling adequacy of endoscopic ultrasonography-fine needle aspiration. Some patients with poorly differentiated PNETs have invasion of the pancreatic duct. Endoscopic retrograde cholangio pancreatography is useful for evaluating these patients.

Copyright©2017 Giovanna Dantas Fulco et al. This is an open access article distributed under the Creative Commons Attribution License, which permits unrestricted use, distribution, and reproduction in any medium, provided the original work is properly cited.

## **INTRODUCTION**

Pancreatic neuroendocrine tumors (PNETs) are a rare group of heterogeneousneoplasms[1-3]. PNETS can be classified as either functional or non-functional according to the presence of biologically active hormones and characteristic symptoms. PNETS show a wide range of malignant potential which range from slow-growing and non-infiltrative tumors to locally invasive and metastasizing tumors. Significant advances in diagnostic modalities have been made over the past decade. Although many reviews describe the utility of cross-sectional imaging modalities, the utility of endoscopic modalities in this area has not been well discussed.

\*Corresponding author: Giovanna Dantas Fulco Biotechnology, Potiguar University (UnP) - Laureate International Universities - School of Health, Natal, RN, Brazil This article provides a comprehensive review of PNETs and an update on advances in this area.

## **MATERIALS AND METHODS**

This work consists of a literature review in the databases PubMed, Scielo, Scopus and Web of Science. Data was collected on case reports, cohort studies and literary reviews, systematic review, randomized clinical trials and metanalys is using the keywords "neuroendocrine tumors, pancreas, biochemical markers, radiology, digestive system endoscopy, endosonography". The method used the following guiding question: "what are the main results and scientific evidence identified in national and international bibliographic production, over the last thirty years, concerning the diagnostic strategies of Neuroendocrine tumors of the

pancreas?". During an initial survey, we identified 216 articles, which were evaluated by all the authors, according to the following inclusion criteria: articles published in Portuguese, English or Spanish that presented combinations of the selected keywords in the title or abstract, published between January 1985 and December 2017. After this initial selection, all the abstracts were read and repeated articles from different databases and those that did not cover the theme proposed were excluded. Although articles were selected based on effective updates in treatment, therapeutic failure was not used as a criterion for exclusion. The particularities of the disease presentation in each case were considered, according to the methodology of each study. The final material featured 95 scientific articles.

## LITERATURE REVIEW AND DISCUSSION

### Clinical and biological presentation

#### Functional PNETs

Some PNETs are functional. The excess hormones produced lead to a variety of hormone-related symptoms (Table 1). In these patients, early diagnosis is often possible even ifthe tumor is small.

**Table 1** Subtypes of functioning PNETs classified by the secreted hormone.

Subtype	Percentage	Secreted hormone	Rate of malignancy	Clinical symptoms due to hormone
Insulinoma	40%-60%	Insulin	< 10%	Hypoglycemia
Gastrinoma	20%-50%	Gastrin	60%-90%	Peptic ulcer, Gastroesophageal reflux disease, diarrhea
Glucagonoma	Rare	Glucagon	50%-80%	Necrolytic migratory erythema, diabetes, venous thrombosis, depression
Somatostatinoma	Rare	Somatostatin	> 70%	Diabetes, hypochlorhydri, cholelithiasis, diarrhea
VIPoma	Rare	Vasoactive Intestinal Peptide	40%-70%	Watery diarrhea, hypokalemia,

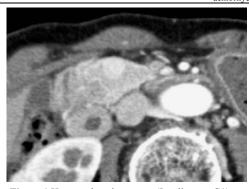

Figure 1 Hyper-enhancing tumor (Insulinoma, G1)

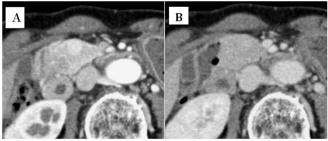

**Figures 1a-b** Computed tomography scan images in the transverse plane during the arterial and the portal venous phase show a small hypervascularized tumor in the pancreas with sharp margins.

Gastrinomas are the second most common among PNETs. Gastrinomas are also small pancreatic tumorsgenerally 1-3cm. About 80% are found within the "gastrinoma triangle" defined as the confluence of the cystic and common bile duct superiorly, the second and third portions of the duodenum inferiorly, and the neck and body of the pancreas medially. Gastrinomas also are often associated with MEN1 syndrome. In gastrinomas, dynamic CT scans often show a delayed enhancement persistent in the delayed phase due to the presence of fibrosis.

CT scan imaging of other functioning PNETs includes purely cystic tumors in 10%,a common pattern of PNETs associated with MEN1, and complex solid and cystic appearance and calcified tumors in less than 5% (Fig. 2) [12].

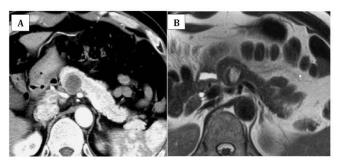

Figure 2 Cystic and hyperenhancing tumor (Non-functional tumor, G2) 2a: A Dynamic computed tomography scan image obtained during the arterial phase shows a large mass with solid and cystic components. 2b: A T2-weighted magnetic resonance image shows a small lesion with high signal intensity.

The differential diagnosis of hypervascularized PNETs includes pancreatic metastases from a renal cell carcinoma and an intrapancreatic accessory spleen. In addition, pancreatic arterio-venous malformationsalso have an appearance similar to small hypervascularized PNETs.CT scan findings in patients with pancreaticmetastases fromrenalcellcarcinoma and patients with hypervascular PNETs were compared with a focus on the relative percentage washout (RPW). The mean RPW in the renal cell carcinoma group was significantly higher than that in the PNET group [13].Multiple hypervascular PNETs is frequently seen in patients withMEN1as well as in those with metastases from renal cell carcinoma.

## Non-functioning tumors

On CT and MR imaging, non-functioning PNETs are seenas large pancreatic masses with heterogeneous enhancement because of necrotic and hemorrhagic changes. Patients with hypo-enhancing tumors (Fig. 3) generally have a worse prognosis after resection compared to patients with hyperenhancing lesions or a cystic appearance with hyper-enhancing tumors [14].

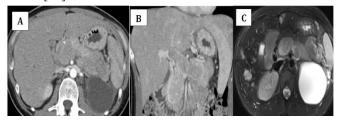

Figure 3 Hypo-enhancing tumor (Non-functional tumor). 3a: Computed tomography images during the arterial phase show a hypovascularized tumor of the pancreas as shown in pancreatic adenocarcinoma. The lesion has a worse prognosis compared with hyperechoic or cystic and hyper-enhancing tumors.3b: Computed tomography images during the portal venous phase show a tumor thrombus in the portal vein.3c: Magnetic Resonance images: A T2-weighted image shows a heterogenous hyperintense tumor.

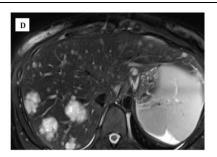

**Figure 3d** Magnetic Resonance images: A T2-weighted image shows multiple liver metastases better depicted than on computed tomography scan.

#### Staging

CT scan plays a major role in the staging of these lesions. The TNM stage and the extent of distant metastases, especially to the liver, are the most important prognostic factors. Liver metastases correlate with the prognosis [15, 16] and are important parameters in developing the optimal treatment plan. Other typical sites for metastases from PNETs include abdominal and mediastinal lymph nodes, peritoneum, and bone. The frequency of metastatic disease in each of these sites depends on the biologic behavior of the primary tumor, the stage of disease and differentiation of the primary tumor [17]. CT scan and somatostatin receptor scintigraphy (SRS) complement each other for the staging of PNETs. While CT scan is more sensitive for detecting lung, liver and brain metastases, SRS is more sensitive for detecting metastases to bones and the mediastinum[9,18-19].

## Magnetic Resonance Imaging (MR)

#### Primary tumor

MR imaging protocols for PNETs should include T1-(T1W) and T2- weighted (T2W) sequences, dynamic three-dimensional (3D) sequences before and after intravenous administration of a gadolinium chelate with multi-arterial, venous and delayed over 5min acquisition and diffusion-weighted (DWI) sequences. Fat suppression on T1W and T2W images is useful to maximize the signal intensity differences between the pancreatic tumor and the adjacent normal pancreatic tissue. Similar to CT scan, T1W images delayed over 5 min images improve tumor detection[10]. Diffusion-weighted images increase the sensitivity to detect the primary pancreatic tumor as well as associated liver metastases [20].

#### Functioning tumors

In most functioning PNETs, MRI shows low signal intensity on T1W, high signal intensity on T2W images and intense and early enhancement on dynamic T1W sequences. The T2W sequence with fat suppression is useful to detect hypervascular tumors (typically, insulinoma). However, hypovascular tumors are better detected using the T1W sequence during the arterial phase. Non-hypervascular tumors are surrounded by enhanced normal pancreatic parenchyma. Therefore, strong enhancement of the pancreas in the arterial phase is suitable to detect it. This condition may conceal hypervascular tumors [21] (Fig. 3).

DWIs are useful to show small PNETs due to their excellent image contrast. ADC values are lower than adjacent pancreatic parenchyma in all cases of solid nodules [21]. However, ADC values are higher in the presence of a cystic pattern [22].

#### Non-functioning tumors

On MR images, most PNETs are hyperintense on T2W images and hyper or isointense during the arterial/pancreatic phase of a dynamic study in contrast to pancreatic adenocarcinoma [23]. Tumor vein thromboses (splenic, portal and superior mesenteric veins) are frequent, and vascular invasion is less common with PNETs compared to pancreatic adenocarcinoma [21,23]. Dilatation of the upstream pancreatic and common bile duct is also less common than in pancreatic adenocarcinoma [24].

### Staging

MRI is more sensitive than CT scan, SRS, or US for the detection of liver metastases. It is also the imaging technique with the best inter-observer agreement [7,8] (Fig. 3). Its sensitivity is similar to that of intraoperative US. However, available pre- and intraoperative imaging techniques cannot detect about half of all liver metastases [25]. The addition of DWI sequences to standard MRI revealed additional metastases and led to modifications in patient management. Adding DWI to standard liver MRI provided additional findings for 45% of patients with 1.78 times more new lesions, and resulted in a management change for 18% of patients. DWI sequences added to whole body MRI provided additional findings for 71% of patients, with 1.72 times more lesions, resulting in a management change for 19% of patients [26].

### Radiopharmaceutical Imaging Techniques

## Somatostatin Receptor Scintigraphy (SRS)

Isotope-imaging modalities have a major role in the management of patients with PNETs. Due to the expression of multiple somatostatin receptors (SSTRS) by about 70% of PNETS, functional imaging with somatostatin (SST) analogues is used to detect NETs[27]. Functional imaging with somatostatin analogues is useful first to evaluate the expression of SSTRS.It allows us to assess disease staging, recurrence, and finally to select patient candidate for peptide receptor radio-metabolic treatment (PRRT) by Y90 (Yttrium-90) or Lu177 (Lutetium-177) SST analogues. Poorly differentiated neuroendocrine carcinomas have a low expression of SST receptors and functional imaging with SST analogueshas a very limited role [28].

111-pentetrotide single photon emission computed tomography (SPECT)-SRS (OCTREOSCAN®; Mallinckrodt, St Louis, MO) is the most commonly available somatostatin analogtracer with high affinity for the 2 and 5 subtypes.

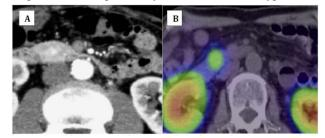

**Figure 4** Tumor detected by somatostatin analogue scintigraphy (Insulinoma, G1)**4a**: Dynamic computed tomography scan shows a hypervascular mass. **4b**: 

111 In-pentetreotide single photon emission tomography (Octreoscan) shows high uptake of somatostatin analogue in pancreas lesions.

Scintigraphic imaging require a 2-day protocol for image acquisition (4h and 24h) with whole body 2D (anterior-

posterior) evaluation at 24h. Currently, SPECT images with 3D and fused images are available. This modality has a higher sensitivity than planar images to localize small primary tumors or distant metastases (Fig. 4).

SRS scintigraphy may help detect pancreatic primary tumors when cross-sectional imaging and EUS show no lesions. SRS scintigraphy sensitivity ranges from 40% to 70%. SRS is more sensitive in detecting well-differentiated gastrinomas, glucagonomas, VIPomas and non-functioning PNETS.

## **FDG PET**

#### Conventional FDG PET/CT

Conventional FDG imaging is not considered a good tracer for NETs. Differentiated G1 NETs are most likely to express the SST receptor, to disclose high SSTA uptake and be negative on FDG PET/CT scan. For staging well- differentiated NETs with high Ki67 indices over 10% and the poorly differentiated variants, FDG PET/CT scan is most useful. In patients with well-differentiated NET and Ki67 over 10%, FDG PET/CT showed higher sensitivity compared to Octreoscan and CT scan with a higher number of detected lesions located in the lymph nodes and bone [29]. Furthermore, FDG uptake is an independent prognostic factor for patients with low-grade gastroenteropancreatic NET(GEPNETS) [30].

F-DOPA PET/CT has had excellent performance for staging midgut tumors. However, studies comparing F-DOPA to Octreoscan in non-midgut digestive NETs showed a better performance of somatostatin analogue imaging compared to F-DOPA with a sensitivity of Octreoscan of 75% compared to 25% for F-DOPA PET/CT [31].

Ga68-SSTA PET also seems to be superior to F-DOPA in a small patient series with well differentiated NETs, including PNETs with sensitivity of 96% for Ga68-SSTA PET/CT as opposed to 56% for F-DOPA PET [32,33]. Ga68PET/CT is more sensitive than Octreoscan with sensitivity of 90% to 100% versus 50% to 80% for Octreoscan. It allows for the detection of micrometastases not seen on Octreoscan, especially in the liver and loco-regional lymph nodes [34,35]. Some studies showed higher sensitivity of Ga68-SSTA PET tracers comparing to CT scan and/or MRI in detecting distant metastases, especially bone metastases in GEPNETs with a sensitivity around 95% to 100% for PET and 60% to 80% for CT. However, further studies comparing Ga68 PET and high quality cross-sectional imaging are needed to define the role of each modality [35-38].

# Carbidopa-assisted FDG PET/CT

The low sensitivity of F-FDOPA PET to detect well-differentiated PNETS may be due to their embryologic origin and the high physiologic radiotracer uptake and retention in the mature exocrine pancreas[39, 40]. Carbidopa (CD) is an efficient inhibitor of the peripheral aromatic amino acid decarboxylase(AADC). The administration of CD improvesinterpretation of <sup>18</sup> F- FDOPA PET images by lowering physiologic pancreatic uptake and increasing tumor-to-background uptake ratios [41,42]. The combination of CD premedication and early acquisition of PET images improves the detection of insulinomas [43,44].

The sensitivity of CD-assisted F-FDOPA PET/CT (90%) is better than that of SRS (68%) for detecting nonfunctional PNETs. Moreover, <sup>18</sup> F-FDOPA PET/CT accurately shows

nodal metastatic spread than SRS. These data suggest that the utility of CD-assisted<sup>18</sup> F-FDOPA PET/CT for non-functioning PNETS when<sup>68</sup> Ga-radiolabeled SSA PET is not yet defined [45].

#### **ENDOSCOPY**

# Endoscopic ultrasonography (EUS)

Endoscopic ultrasonography (EUS) is superior to detect PNETs compared to CT scan,MRI and SRS [46].EUS is particularly useful to detect small (2 to 5mm) pancreatic lesions, such as gastrinomas and insulinomas. The detection rates are from 79% to 94% [47-49] (Fig 5). Due to the proximity of the endoscope, the sensitivity to detect the tumor in the head of the pancreas is higher than in the tail.

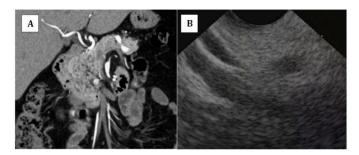

Figure 5 Tumor detected by Endoscopic ultrasound (Non-functioning tumor, G15a: Dynamic computed tomography scan shows a slightly hyper-vascular mass 5b: Endoscopic ultrasound shows a small hyperechoic tumor with well circumscribed margins.

Insulinomas are all located in the pancreas with an average size of under 2cm at the time of diagnosis in 90% of patients. A gastrinoma can be in the pancreas, and are located in the duodenum in 40% to 50% of patients. When located in the duodenum, gastrinomas are frequently small and multiple. The sensitivity of EUS is higher for a pancreatic gastrinoma than an extrapancreatic gastrinoma, probably because of their size. EUSalso can detect adjacent metastatic lymph nodes within the gastrinoma triangle. Contrast-enhanced EUS (CE-EUS) increases the potential for detection of small pancreatic tumors by their ability to detect hypervascular enhancement [50-52]. The vast majority of small PNETs are predominantly hypoechogenic in B-mode (94%)and demonstrate hyperenhancement compared to the surrounding pancreatic parenchyma after contrast injection (90%).

EUS is also used to survey patients at an increased risk of developing PNETs, particularly in MEN type 1. A prospective multi-center study in 90 patients with MEN type 1 comparing MRI and pancreatic EUS showed that 48 (53%) of patients had at least one tumor over 10 mm. EUS detected 86 tumors over 10mm compared to 67 tumors for MRI. EUS failed to identify 16% of patients with pancreatic tumor over 10mm, and 19% patients for MRI. EUS and MRI should be compensated for each other.Both modalities should be performed at the initial evaluation of patients with MEN type 1.

Endoscopic ultrasonography guided fine-needle aspiration (EUS-FNA)

## Ability of EUS-FNA to establish the diagnosis of PNETs

A number of reports have described the excellent ability of EUS-FNA to establish the diagnosis of PNETS, with a sensitivity of 83% to 93% [53-56]. EUS-FNA is essential for

the preoperative diagnosis of PNETs. However, in about 10% to 15 % of patients, EUS-FNA is of little value [53-56].

#### Tumor size

Tumor size was not a significant predictor of adequate sampling. Tumor sunder 10mm were all diagnosed by EUS-FNA[57]. The reason for such a high yield may be the result of high cellularity and minimal stromal fibrosis in these tumors.

#### Tumor location

Tumor location and the amount of intratumoral fibrosis were independent predictors of adequate sampling. Tumors located in the pancreatic body or tail were associated with greater sensitivity [58,59].

## Tumor fibrosis

When tumors containextensive stromal fibrosis (30%),EUS-FNAhas a low diagnostic rate, compared to tumors with minimal fibrosis. Intratumoral fibrosis has been postulated to result from local serotonin production [60,61], as serotonin has been implicated in fibrogenesis. In addition, serotonin has been shown to stimulate fibroblast mitosis in cell culture [62].

Most PNETs are hyper-intense on T2-WI. However, when PNETshave abundant stromal fibrosis, T2-W1shows an isointense or hypointense pattern [63,64]. Therefore, MRI should be performed when EUS-FNA for PNETs is planned. If an isointense or hypointense lesion is found on T2-WI, PNETs with rich fibrosis should be suspected. In such cases, tactics to obtain adequate tissue during EUS-FNAare required. CE-EUS may represent an attractive option in such cases to avoid sampling rich fibrous areas. Hypervascular sites in such lesions on CE-EUS are suitable for EUS-FNA [65]. When CE-EUS is not available, using high negative-pressure suction techniques in EUS-FNA [66-68] or using a larger gauge needle are useful options [55,69].

#### False-positives

False-positive results for PNETs have been reported. They include paraganglioma and pseudopapillary neoplasms (SPN). A report by Kari *et al.* [70] showed that 80% of lesions misclassified as PNETS were actually SPN. Usually, FNA samples demonstrate a pseudopapillary pattern with fibrovascular stalks in SPN. However, in some cases with material crushed during aspiration or inadequate sampling, characteristic features of SPN may not be evident. Additionally, chromogranin A and/or synaptophysin staining is sometimes positive in SPN [71].

Ohara *et al.* reviewed 30 surgical specimens of NETs (24 cases) and SPN (6 cases). They carried out comprehensive immunohistochemical profiling using 9 markers: synaptophysin, chromogranin A, pan-cytokeratin, E-cadherin, progesterone receptor, vimentin,  $\alpha$ -1-antitrypsin, CD10, and  $\beta$ -catenin. E-cadherin staining in NETs, and nuclear labeling of  $\beta$ -catenin in SPNs were the most sensitive and specific markers. Dot-like staining of chromogranin A might indicate the possibility of SPNs rather than NETs. The other six markers were not useful because their expression overlapped widely between NETs and SPNs [72].

The remaininglesions misdiagnosed as PNETsare paraganglioma [73]. In the case of paraganglioma, EUS-FNA is relatively contraindicated because it may cause a severe hypertensive crisis during EUS-FNA [74]. Therefore, when

paraganglioma is suspected, meta-iodobenzylguanidine (MIBG) scintigraphy and/or 24-h urine collection for catecholamines, metanephrines, and vanillylmandelic acid should be conducted before FNA [75].

#### Grading of tumor

The 2010 revised World Health Organization classification grades PNETs as NET-G1 G2 and NEC, based on Ki-67 staining or mitosis rates. Concordance rates between grading of PNETs by EUS-FNA sample and postoperative histology are 77% to 89.5% [76-81].

As for PNET grading, some previous studies have shown that the Ki-67 index by EUS-FNA sample correlates significantly and independently with the clinical outcome of patients with PNETs [55,82-84]. However, other authors have emphasized that metastases can also appear in PNETs with a low Ki-67 index by cytological or histological samples [85,86].

The use of EUS-FNA samples for PNET grading has several limitations. As in surgical samples, the Ki-67 index from cytological samples can be calculated either in hot spot areas or can be estimated by dividing all positive tumor cells by total tumor cells in the smear. However, PNETs are heterogeneous tumors and the identification of hotspot areas in FNA specimens is difficult. FNA sample size is limited and cannot represent all tumor zones. Therefore, hotspot areas can be overlooked[77,78,85]. G2 tumors are particularly noted for their heterogeneity, and these tumors account for most of the discrepant cases. Authors who have correlated Ki-67 index in cytological and tissue samples have found both under-staging and upstaging of PNETS in cytological specimens, although under-staging has been more frequent[77].

As for the size of the lesions, Unno *et al.* found that there was a significant difference in tumor size in cases with concordant and discordant Ki-67 indices. When the tumor is large, the Ki-67 indexobtained from EUS-FNA and surgical samples show a discrepancy [80]. They propose a tumor size of 18 mm as a cutoff to improve reliability of Ki-67 estimation in cytological samples.

In summary, PNETs with higher Ki-67 index from cytology specimens have a tendency towards a worse outcome. However, some patients with tumors classified as G1 on EUS-FNA samples died due to PNETs or had tumor progression. On cytological sample, a G2/G3 result presumablysuggests worse prognosis, but a G1 result does not necessarily suggest a good outcome [86]

#### Endoscopic retrograde cholangiopancreatography (ERCP)

In typical PNETs, pancreatography has normal findings or shows only displacement of the main pancreatic duct(MPD). Usually duct obstruction is common in adenocarcinoma of the pancreas, andthe intraductal growth of PNETs with narrowing or occlusion of MPD is rare. Fibrosis and compression by the tumor result in narrowing, and invasion or occupation of the tumor occur with occlusion of the MPD[87](Fig 6). Since the prognosis of patients with PNETs within the lumen of the MPD is worse compared to typical PNETs[88], endoscopic retrograde cholangiopancreatography (ERCP) is useful to predict the prognosis of patients with PNETs. In patients with PNETs invading the pancreatic duct, poorly differentiated intraductal adenocarcinoma (IDA)s may transform into NECs [89].

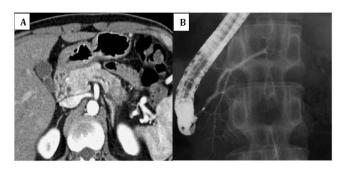

**Figure 6** Tumor occupying the pancreatic duct. This lesion has a worse prognosis. (Non-functional tumor, NEC). **6a**: Dynamic computed tomography scan shows a hypo-enhanced tumor in the pancreatic duct.**6b**: Endoscopic retrograde cholangiopancreatography also shows a filling defect in the pancreatic duct.

In patients with intraductal papillary mucinous neoplasms (IPMN) of the pancreas, pancreatic endocrine neoplasms may arise as well as intraductal papillary mucinous carcinoma (IPMC) and ductal adenocarcinoma [90]. When ERCP shows intraductal growth of tumor, anaplastic-type pancreatic adenocarcinoma and acinar cell carcinoma must be considered as well as NETs [91-95].

#### **CONCLUSIONS**

Neuroendocrine tumors of the pancreas are a heterogeneous group of neoplasms that are generally slow growing. However, they may become incurable if they progress to unresectable metastatic disease. A combination of US, CT scan, MRI, radiopharmaceutical imaging techniques, and endoscopic techniques are useful for the diagnosis and grading of patients with PNETs.

# References

- Billimoria KY, Tomlinson JS, Merkow RP, Stewart AK, Ko CY, Talamonti MS, Bentrem DJ. Clinicopathologic features and treatment trends of pancreatic neuroendocrine tumors: analysis of 9821 patients. *J Gastrointest Surg* 2007; 11: 1460-1467.
- 2. Yao JC, Hassan M, Phan A, Dagohoy C, Leary C, Mares JE, *et al.* One hundred years after "carcinoid": epidemiology of and prognostic factors for neuroendocrine tumors in 35,825 cases in the United States. *J Clin Oncol* 2008; 26: 3063-3072.
- 3. Tsikitis VL, Wertheim BC, Guerrero MA. Trends of incidence and survival of gastrointestinal neuroendocrine tumors in the United States: a seer analysis. *J Cancer* 2012; 3: 292-302.
- 4. Oshikawa O, Tanaka S, Ioka T, Nakaizumi A, Hamada Y, Mitani T. Dynamic sonography of pancreatic tumors: comparison with dynamic CT. *AJR Am J Roentgenol* 2002; 178: 1133-1137.
- Del Prete M, Di Sarno A, Modica R, Lassandro F, Giorgio A, Bianco A et al. Role of contrast-enhanced ultrasound to define prognosis and predict response to biotherapy in pancreatic neuroendocrine tumors. J Endocrinol Invest 2017 Jun 30.
- 6. Fidler JL, Fletcher JG, Reading CC, Andrews JC, Thompson GB, Grant CS, Service FJ. Preoperative detection of pancreatic insulinomas on multiphasic helical CT. *AJR Am J Roentgenol* 2003; 181: 775-780.

- 7. Paulson EK, McDermott VG, Keogan MT, DeLong DM, Frederick MG, Nelson RC. Carcinoid metastases to the liver: role of triple-phase helical CT. *Radiology* 1998; 206: 143-150.
- 8. Dromain C, de Baere T, Baudin E, Galline J, Ducreux M, Boige V, *et al.* MR imaging of hepatic metastases caused by neuroendocrine tumors: comparing four techniques. *AJR Am J Roentgenol* 2003; 180: 121-128.
- 9. Dromain C, de Baere T, Lumbroso J, Caillet H, Laplanche A, Boige V, *et al.* Detection of liver metastases from endocrine tumors: a prospective comparison of somatostatin receptor scintigraphy, computed tomography, and magnetic resonance imaging. *J Clin Oncol* 2005; 23: 70-78.
- Ichikawa T, Peterson MS, Federle MP, Baron RL, Haradome H, Kawamori Y, et al. Islet cell tumor of the pancreas: biphasic CT versus MR imaging in tumor detection. Radiology 2000; 216: 163-171.
- 11. Sheth S, Hruban RK, Fishman EK. Helical CT of islet cell tumor of the pancreas: typical and atypical manifestation. *AJR Am J Roentgenol* 2002; 179: 725-730.
- Gallotti A, Johnston RP, Bonaffini PA, Ingkakul T, Deshpande V, Fernández-del Castillo C, Sahani DV. Incidental neuroendocrine tumors of the pancreas: MDCT findings and features of malignancy. *AJR Am J Roentgenol* 2013; 200: 355-362.
- 13. Kang TW, Kim SH, Lee J, Kim AY, Jang KM, Choi D, Kim MJ. Differentiation between pancreatic metastases from renal cell carcinoma and hypervascular neuroendocrine tumour: Use of relative percentage washout value and its clinical implication. *Eur J Radiol* 2015; 84: 2089-2096.
- 14. Worhunsky DJ, Krampitz GW, Poullos PD, Visser BC, Kunz PL, Fisher GA, *et al.* Pancreatic neuroendocrine tumours: hypoenhancement on arterial phase computed tomography predicts biological aggressiveness. HPB(Oxford) 2014; 16: 304-311.
- 15. [Palazzo M, Lombard-Bohas C, Cadiot G, Matysiak-Budnik T, Rebours V, Vullierme MP, *et al.* Ki67 proliferation index, hepatic tumor load, and pretreatment tumor growth predict the antitumoral efficacy of lanreotide in patients with malignant digestive neuroendocrine tumors. *Eur J Gastroenterol Hepatol* 2013; 25: 232-238.
- Durante C, Boukheris H, Dromain C, Duvillard P, Leboulleux S, Elias D, et al. Prognostic factors influencing survival from metastatic (stage IV) gastroenteropancreatic well-differentiated endocrine carcinoma. Endocr Relat Cancer 2009; 16: 585-597.
- 17. Bhosale P, Shah A, Wei W, Varadhachary G, Johnson V, Shah V, Kundra V. Carcinoid tumours: predicting the location of the primary neoplasm based on the sites of metastases. *Eur Radiol* 2013; 23: 400-407.
- 18. Leboulleux S, Dromain C, Vataire AL, Malka D, Aupérin A, Lum- broso J, *et al.* Prediction and diagnosis of bone metastases in well-differentiated gastro-entero-pancreatic endocrine cancer: a prospective comparison of whole body magnetic resonance imaging and somatostatin receptor scintigraphy. *J Clin Endocrinol Metab* 2008; 93: 3021-3028.
- 19. Panzuto F, Falconi M, Nasoni S, Angeletti S, Moretti A, Bezzi M, *et al.* Staging of digestive endocrine tumours

- using helical computed tomography and somatostatin receptor scintigraphy. *Ann Oncol* 2003; 14: 586-591.
- 20. D'Assignies G, Fina P, Bruno O, Vullierme MP, Tubach F, Paradis V, *et al.* High sensitivity of diffusion-weighted MR imaging for the detection of liver metastases from neuroendocrine tumors: comparison with T2-weighted and dynamic gadolinium-enhanced MR imaging. *Radiology* 2013; 268: 390-399.
- 21. Caramella C, Dromain C, De Baere T, Boulet B, Schlumberger M, Ducreux M, Baudin E. Endocrine pancreatic tumors: which are the most useful MRI sequences? *Eur Radiol* 2010; 20: 2618-2627.
- 22. Brenner R1, Metens T, Bali M, Demetter P, Matos C. Pancreatic neuroendocrine tumor: added value of fusion of T2-weighted imaging and high b-value diffusion-weighted imaging for tumor detection. *Eur J Radiol* 2012; 81: e746-749.
- 23. Manfredi R, Bonatti M, Mantovani W, Graziani R, Segala D, Capelli P, *et al.* Non-hyperfunctioning neuroendocrine tumours of the pancreas: MR imaging appearance and correlation with their biological behaviour. *Eur Radiol* 2013; 23: 3029-3039.
- 24. Kim JH, Eun HW, Kim YJ, Lee JM, Han JK, Choi BI. Pancreatic neuroendocrine tumour (PNETS): staging accuracy of MDCT and its diagnostic performance for the differentiation of PNETS with uncommon CT findings from pancreatic adenocarcinoma. *Eur Radiol* 2016; 26:1338-1347.
- 25. Elias D, Lefevre JH, Duvillard P, Goéré D, Dromain C, Dumont F, Baudin E. Hepatic metastases from neuroendocrine tumors with a "thin slice" pathological examination: they are many more than you think. *Ann Surg* 2010; 251: 307-310.
- 26. Moryoussef F, de Mestier L, Belkebir M, Deguelte-Lardière S, Brixi H, Kianmanesh R, et al. Impact on management of liver and whole-body diffusion-weighted magnetic resonance imaging sequences for neuroendocrine tumors: a pilot study. Neuroendocrinology 2017; 104: 264-272.
- 27. Papotti M, Bongiovanni M, Volante M, Allìa E, Landolfi S, Helboe L, et al. Expression of somatostatin receptor types 1-5 in 81 cases of gastrointestinal and pancreatic endocrine tumors. A correlative immunohistochemical and reverse-transcriptase polymerase chain reaction analysis. Virchows Arch 2002; 440: 461-475.
- 28. Alexander HR, Fraker DL, Norton JA, Bartlett DL, Tio L, Benjamin SB, *et al.* Prospective study of somatostatin receptor scintigraphy and its effect on operative outcome in patients with Zollinger-Ellison syndrome. Ann Surg 1998; 228: 228-238.
- 29. Abgral R, Leboulleux S, Déandreis D, Aupérin A, Lumbroso J, Dromain C, *et al.* Performance of (18)fluorodeoxyglucose-positron emission tomography and somatostatin receptor scintigraphy for high Ki67 (≥ 10%) well-differentiated endocrine carcinoma staging. *J Clin Endocrinol Metab* 2011; 96: 665-671.
- 30. Garin E, Le Jeune F, Devillers A, Cuggia M, de Lajarte-Thirouard AS, Bouriel C, *et al.* Predictive value of 18F-FDG PET and somatostatin receptor scintigraphy in patients with metastatic endocrine tumors. *J Nucl Med* 2009; 50: 858-864.

- 31. Montravers F, Grahek D, Kerrou K, Ruszniewski P, de Beco V, Aide N, *et al.* Can fluorodihydroxyphenylalanine PET replace somatostatin receptor scintigraphy in patients with digestive endocrine tumors? *J Nucl Med* 2006; 47: 1455-1462.
- 32. Ambrosini V, Tomassetti P, Castellucci P, Campana D, Montini G, Rubello D, *et al.* Comparison between 68Ga-DOTA-NOC and 18F-DOPA PET for the detection of gastro-entero-pancreatic and lung neuro-endocrine tumours. *Eur J Nucl Med Mol Imaging* 2008; 35: 1431-1438.
- 33. Haug A, Auernhammer CJ, Wängler B, Tiling R, Schmidt G, Göke B, *et al.* Intraindividual comparison of 68Ga-DOTA- TATE and 18F-DOPA PET in patients with well-differentiated metastatic neuroendocrine tumours. *Eur J Nucl Med Mol Imaging* 2009; 36: 765-770
- 34. Gabriel M, Decristoforo C, Kendler D, Dobrozemsky G, Heute D, Uprimny C, *et al.* 68Ga-DOTA-Tyr3-octreotide PET in neuroendocrine tumors: comparison with somatostatin receptor scintigraphy and CT. *J Nucl Med* 2007;48:508-518.
- 35. Schmid-Tannwald C, Schmid-Tannwald CM, Morelli JN, Neumann R, Haug AR, Jansen N, *et al.* Comparison of abdominal MRI with diffusion-weighted imaging to 68Ga-DOTATATE PET/CT in detection of neuroendocrine tumors of the pancreas. *Eur J Nucl Med Mol Imaging* 2013; 40: 897-907.
- 36. Putzer D, Gabriel M, Henninger B, Kendler D, Uprimny C, Dobrozemsky G, *et al.* Bone metastases in patients with neuroendocrine tumor: 68 Ga-DOTA-Tyr3-octreotide PET in comparison to CT and bone scintigraphy. *J Nucl Med* 2009; 50: 1214-1221.
- 37. Ambrosini V, Nanni C, Zompatori M, Campana D, Tomassetti P, Castellucci P, *et al.* (68)Ga-DOTA-NOC PET/CT in comparison with CT for the detection of bone metastasis in patients with neuroendocrine tumours. *Eur J Nucl Med Mol Imaging* 2010; 37: 722-727.
- 38. Sadowski SM, Neychev V, Millo C, Shih J, Nilubol N, Herscovitch P, *et al.* Prospective study of 68Ga-DOTATATE positron emission tomography/computed tomography for detecting gastro-entero-pancreatic neuroendocrine tumors and unknown primary sites. *J Clin Oncol* 2016; 34: 588-596.
- 39. Montravers F, Kerrou K, Nataf V, Huchet V, Lotz JP, Rusz- niewski P, *et al.* Impact of fluorodihydroxyphenylalanine-18F positron emission tomography on management of adult patients with documented or occult digestive endocrine tumors. *J Clin Endocrinol Metab* 2009; 94: 1295-1301.
- 40. Tessonnier L, Sebag F, Ghander C, De Micco C, Reynaud R, Palazzo FF, et al. Limited value of 18F-F-DOPA PET to localize pancreatic insulin-secreting tumors in adults with hyperinsulinemic hypoglycemia. J Clin Endocrinol Metab 2010; 95: 303-307.
- 41. Orlefors H, Sundin A, Garske U, Juhlin C, Oberg K, Skogseid B, *et al.* Whole-body (11)C-5-hydroxytryptophan positron emission tomography as a universal imaging technique for neuroendocrine tumors: comparison with somatostatin receptor scintigraphy and computed tomography. *J Clin Endocrinol Metab* 2005; 90: 3392-3400.

- 42. Neels OC, Koopmans KP, Jager PL, Vercauteren L, van Waarde A, Doorduin J, *et al.* Manipulation of [11C]-5-hydroxytryptophan and 6-[18F]fluoro-3,4-dihydroxy-L-phenylalanine accumulation in neuroendocrine tumor cells. *Cancer Res* 2008; 68: 7183-7190.
- 43. Imperiale A, Sebag F, Vix M, Castinetti F, Kessler L, Moreau F, et al. 18F-FDOPA PET/CT imaging of insulinoma revisited. Eur J Nucl Med Mol Imaging 2015; 42: 409-418.
- 44. Imperiale A, Bahougne T, Goichot B, Bachellier P, Ta'ieb D, Namer IJ. Dynamic 18F-FDOPA PET findings after carbidopa premedication in 2 adult patients with insulinoma-related hyperinsulinemic hypoglycemia. *Clin Nucl Med* 2015; 40: 682-684.
- 45. Helali M, Addeo P, Heimburger C, Detour J, Goichot B, Bachellier P, et al. Carbidopa-assisted 18F-fluorodihydroxyphenylalanine PET/CT for the localization and staging of non-functioning neuroendocrine pancreatic tumors. Ann Nucl Med 2016; 30: 659-668.
- 46. van Asselt SJ, Brouwers AH, van Dullemen HM, van der Jagt EJ, Bongaerts AH, Kema IP, *et al.* EUS is superior for detection of pancreatic lesions compared with standard imaging in patients with multiple endocrine neoplasia type 1. *Gastrointest Endosc* 2015; 81: 159-167.
- 47. Sotoudehmanesh R, Hedayat A, Shirazian N, Shahraeeni S, Ainechi S, Zeinali F, Kolahdoozan S. Endoscopic ultrasonogrphy (EUS) in the localization of insulinoma. *Endocrine* 2007; 31: 238-241.
- 48. Thomas-Marques L, Murat A, Delemer B, Penfornis A, Cardot-Bauters C, Baudin E, *et al.* Prospective endoscopic ultrasonographic evaluation of the frequency of nonfunctioning pancreaticoduodenal endocrine tumors in patients with multiple endocrine neoplasia type 1. *Am J Gastroenterol* 2006; 101: 266-273.
- Kann PH, Moll R, Bartsch D, Pfützner A, Forst T, Tamagno G, et al. Endoscopic ultrasound-guided fineneedle aspiration biopsy (EUS-FNA) in insulinomas: Indications and clinical relevance in a single investigator cohort of 47 patients. Endocrine 2017; 56: 158-163.
- 50. Kitano M, Kudo M, Yamao K, Takagi T, Sakamoto H, Komaki T, *et al.* Characterization of small solid tumors in the pancreas: the value of contrast-enhanced harmonic endoscopic ultrasonography. *Am J Gastroenterol* 2012; 107: 303-310.
- 51. Braden B, Jenssen C, D'Onofrio M, Hocke M, Will U, Möller K, *et al.* B-mode and contrast-enhancement characteristics of small nonincidental neuroendocrine pancreatic tumors. *Endosc Ultrasound* 2017; 6: 49-54.
- 52. Barbe C, Murat A, Dupas B, Ruszniewski P, Tabarin A, Vullierme MP, *et al.* Magnetic resonance imaging versus endoscopic ultrasonography for the detection of pancreatic tumours in multiple endocrine neoplasia type 1. *Dig Liver Dis* 2012; 44: 228-234.
- 53. Gornals J, Varas M, Catala I, Maisterra S, Pons C, Bargalló D, *et al.* Definitive diagnosis of neuroendocrine tumors using fine-needle aspiration-puncture guided by endoscopic ultrasonography. *Rev Esp Enferm Dig* 2011; 103: 123-128.

- Pais SA, Al-Haddad M, Mohamadnejad M, Leblanc JK, Sherman S, McHenry L, DeWitt JM. EUS for pancreatic neuroendocrine tumors: a single-center, 11year experience. *Gastrointest Endosc* 2010; 71: 1185-1193.
- 55. Larghi A, Capurso G, Carnuccio A, Ricci R, Alfieri S, Galasso D, et al. Ki-67 grading of nonfunctioning pancreatic neuroendocrine tumors on histologic samples obtained by EUS-guided fine-needle tissue acquisition: a prospective study. Gastrointest Endosc 2012; 76: 570-577.
- 56. Atiq M, Bhutani MS, Bektas M, Lee JE, Gong Y, Tamm EP, *et al.* EUS-FNA for pancreatic neuroendocrine tumors: a tertiary cancer center experience. *Dig Dis Sci* 2012; 57: 791-800.
- Hijioka S, Hara K, Mizuno N, Imaoka H, Bhatia V, Mekky MA, et al. Diagnostic performance and factors influencing the accuracy of EUS-FNA of pancreatic neuroendocrine neoplasms. J Gastroenterol 2016; 51: 923-930.
- 58. Haba S, Yamao K, Bhatia V, Mizuno N, Hara K, Hijioka S, *et al.* Diagnostic ability and factors affecting accuracy of endoscopic ultrasound-guided fine needle aspiration for pancreatic solid lesions: Japanese large single center experience. *J Gastroenterol* 2013; 48: 973-981.
- Nakai Y, Isayama H, Chang KJ, Yamamoto N, Hamada T, Uchino R, et al. Slow pull versus suction in endoscopic ultrasound-guided fine-needle aspiration of pancreatic solid masses. Dig Dis Sci 2014; 59: 1578-1585.
- 60. McCall CM, Shi C, Klein AP, Konukiewitz B, Edil BH, Ellison TA, *et al.* Serotonin expression in pancreatic neuroendocrine tumors correlates with a trabecular histologic pattern and large duct involvement. *Hum Pathol* 2012; 43: 1169-1176.
- 61. Shi C, Siegelman SS, Kawamoto S, Wolfgang CL, Schulick RD, Maitra A, Hruban RH. Pancreatic duct stenosis secondary to small endocrine neoplasms: a manifestation of serotonin production? *Radiology* 2010; 257: 107-114.
- 62. Lee SL, Wang WW, Lanzillo JJ, Fanburg BL. Serotonin produces both hyperplasia and hypertrophy of bovine pulmonary artery smooth muscle cells in culture. Am *J Physiol.* 1994; 266: L46–52.
- 63. Thoeni RF, Mueller-Lisse UG, Chan R, Do NK, Shyn PB. Detection of small, functional islet cell tumors in the pancreas: selection of MR imaging sequences for optimal sensitivity. *Radiology* 2000; 214: 483-490.
- 64. Lewis RB, Lattin GE Jr, Paal E. Pancreatic endocrine tumors: radiologic-clinicopathologic correlation. *Radiographics* 2010; 30: 1445-1464.
- 65. Kitano M, Kamata K, Imai H, Miyata T, Yasukawa S, Yanagisawa A, Kudo M. Contrast-enhanced harmonic endoscopic ultrasonography for pancreatobiliary diseases. *Dig Endosc* 2015; 27(Suppl 1): 60-67.
- 66. Kudo T, Kawakami H, Hayashi T, Yasuda I, Mukai T, Inoue H, et al. High and low negative pressure suction techniques in EUS-guided fine-needle tissue acquisition by using 25-gauge needles: a multicenter, prospective, randomized, controlled trial. Gastrointest Endosc 2014; 80: 1030-1037.

- 67. Puri R, Vilmann P, Saftoiu A, Skov BG, Linnemann D, Hassan H, *et al.* Randomized controlled trial of endoscopic ultrasound-guided fine-needle sampling with or without suction for better cytological diagnosis. *Scand J Gastroenterol* 2009; 44: 499-504.
- 68. Kawakami H, Kubota Y, Sakamoto N. Endoscopic ultrasound- guided fine-needle aspiration of gastrointestinal and pancreatic tumors: is negative pressure helpful or does it suck? *Dig Dis Sci.* 2016; 61: 660-662.
- 69. Sakamoto H, Kitano M, Komaki T, Noda K, Chikugo T, Dote K, *et al.* Prospective comparative study of the EUS guided 25-gauge FNA needle with the 19-gauge Trucut needle and 22-gauge FNA needle in patients with solid pancreatic masses. *J Gastroenterol Hepatol* 2009; 24: 384-390.
- Hooper K, Mukhtar F, Li S, Eltoum IA. Diagnostic error assessment and associated harm of endoscopic ultrasound-guided fine-needle aspiration of neuroendocrine neoplasms of the pancreas. *Cancer Cytopathol* 2013; 121: 653-660.
- 71. Burford H, Baloch Z, Liu X, Jhala D, Siegal GP, Jhala N. E-cadherin/beta-catenin and CD10: a limited immunohistochemical panel to distinguish pancreatic endocrine neoplasm from solid pseudopapillary neoplasm of the pancreas on endoscopic ultrasound-guided fine-needle aspirates of the pancreas. *Am J Clin Pathol* 2009; 132: 831-839.
- 72. Ohara Y, Oda T, Hashimoto S, Akashi Y, Miyamoto R, Enomoto T, *et al.* Pancreatic neuroendocrine tumor and solid-pseudopapillary neoplasm: Key immunohistochemical profiles for differential diagnosis. *World J Gastroenterol* 2016; 22: 8596-8604.
- 73. Ganc RL, Castro ACF, Colaiacovo R, Vigil R, Rossini LG, Altenfelder R. Endoscopic ultra- sound-guided fine needle aspiration for the diagnosis of nonfunctional paragangliomas: a case report and review of the literature. *Endosc Ultrasound*. 2012: 1:108-109.
- 74. Kubota K, Kato S, Mawatari H, Iida H, Akiyama T, Fujita K, *et al.* Risky endoscopic ultra- sonographyguided fine-needle aspiration for asymptomatic retroperitoneal tumors. *Dig Endosc* 2010; 22: 144-146.
- 75. Baguet JP, Hammer L, Tremel F, Mangin L, Mallion JM. Metastatic phaeochromocytoma: risks of diagnostic needle puncture and treatment by arterial embolisation. *J Hum Hypertens* 2001; 15: 209-211.
- 76. Carlinfante G, Baccarini P, Berretti D, Cassetti T, Cavina M, Conigliaro R, *et al.* Ki-67 cytological index can distinguish well-differentiated from poorly differentiated pancreatic neuroendocrine tumors: a comparative cytohistological study of 53 cases. *Virchows Arch* 2014; 465: 49-55.
- Farrell JM, Pang JC, Kim GE, Tabatabai ZL. Pancreatic neuroendocrine tumors: accurate grading with Ki-67 index on fine-needle aspiration specimens using the WHO 2010/ENETS criteria. *Cancer Cytopathol* 2014; 122: 770-778.
- Hasegawa T, Yamao K, Hijioka S, Bhatia V, Mizuno N, Hara K, et al. Evaluation of Ki-67index in EUS-FNA specimens for the assessment of malignancy risk in pancreatic neuroendocrine tumors. Endoscopy 2014; 46: 32-38.

- 79. Remes SM, Tuominen VJ, Helin H, Isola J, Arola J. Grading of neuroendocrine tumors with Ki-67 requires high-quality assessment practices. *Am J Surg Pathol* 2012; 36: 1359-1363.
- 80. Unno J, Kanno A, Masamune A, Kasajima A, Fujishima F, Ishida K, *et al.* The usefulness of endoscopic ultrasound-guided fine-needle aspiration for the diagnosis of pancreatic neuroendocrine tumors based on the World Health Organization classification. *Scand J Gastroenterol* 2014; 49: 1367-1374.
- 81. Weynand B, Borbath I, Bernard V, Sempoux C, Gigot JF, Hubert C, *et al.* Pancreaticneuroendocrine tumour grading on endoscopic ultrasound-guided fine needle aspiration: high reproducibility and inter-observer agreement of the Ki-67 labelling index. *Cytopathology* 2014; 25: 389-395.
- 82. Adsay V. Ki67 labeling index in neuroendocrine tumors of the gastrointestinal and pancreatobiliary tract: To count or not to count is not the question, but rather how to count. *Am J Surg Pathol* 2012; 36: 1743-1746.
- 83. Alexiev BA, Darwin PE, Goloubeva O, Ioffe OB. Proliferative rate in endoscopic ultrasound fine-needle aspiration of pancreatic endocrine tumors: Correlation with clinical behavior. *Cancer* 2009; 117: 40-45.
- 84. McCall CM, Shi C, Cornish TC, Klimstra DS, Tang LH, Basturk O, *et al.* Grading of well- differentiated pancreatic neuroendocrine tumors is improved by the inclusion of both Ki67 proliferative index and mitotic rate. *Am J Surg Pathol* 2013; 37: 1671-1677.
- 85. Yang Z, Tang LH, Klimstra DS. Effect of tumor heterogeneity on the assessment of Ki67 labeling index in well-differentiated neuroendocrine tumors metastatic to the liver: Implications for prognostic stratification. *Am J Surg Pathol* 2011; 35: 853-860.
- 86. Díaz Del Arco C, Esteban López-Jamar JM, Ortega Medina L, Díaz Pérez JÁ, Fernández Aceñero MJ. Fineneedle aspiration biopsy of pancreatic neuroendocrine tumors: Correlation between Ki-67 index in cytological samples and clinical behavior. *Diagn Cytopathol*. 2017; 45: 29-35.
- 87. Seki M, Ohta H, Ninomiya E, Aruga A, Murakami Y, Yanagisawa A, *et al.* Pancreatic endocrine tumor: pancreatographic features. *Suizou* (pancreas) 2001; 16: 438-447.
- 88. [88] Inagaki M, Watanabe K, Yoshikawa D, Suzuki S, Ishizaki A, Matsumoto K, *et al*. A malignant nonfunctioning pancreatic endocrine tumor with a unique pattern of intraductal growth. *J Hepatobiliary Pancreat Surg* 2007; 14: 318-323.
- 89. Kimura T, Miyamoto H, Fukuya A, Kitamura S, Okamoto K, Kimura M, *et al.* Neuroendocrine carcinoma of the pancreas with similar genetic alterations to invasive ductal adenocarcinoma. *Clin J Gastroenterol* 2016; 9: 261-265.
- 90. Goh BK, Ooi LL, Kumarasinghe MP, Tan YM, Cheow PC, Chow PK, *et al.* Clinicopathological features of patients with concomitant intraductal papillary mucinous neoplasm of the pancreas and pancreatic endocrine neoplasm. *Pancreatology* 2006; 6: 520-526.
- 91. Okazaki M, Makino I, Kitagawa H, Nakanuma S, Hayashi H, Nakagawara H, *et al.* A case report of anaplastic carcinoma of the pancreas with remarkable

- intraductal tumor growth into the main pancreatic duct. World J Gastroenterol 2014; 20: 852-856.
- 92. Hoshimoto S, Matsui J, Miyata R, Takigawa Y, Miyauchi J. Anaplastic carcinoma of the pancreas: Case report and literature review of reported cases in Japan. *World J Gastroenterol* 2016; 22: 8631-8637.
- 93. [Glazer ES, Neill KG, Frakes JM, Coppola D, Hodul PJ, Hoffe SE, *et al.* Systematic Review and Case Series Report of Acinar Cell Carcinoma of the Pancreas. *Cancer Control* 2016; 23: 446-454.
- 94. Wang Y, Wang S, Zhou X, Zhou H, Cui Y, Li Q, Zhang L. Acinar cell carcinoma: a report of 19 cases with a brief review of the literature. *World J Surg Oncol* 2016; 14: 172.
- 95. Jakobsen M, Klöppel G, Detlefsen S. Mixed acinarneuroendocrine carcinoma of the pancreas: a case report and a review. *Histol Histopathol* 2016; 31: 1381-1388.

## How to cite this article:

Giovanna Dantas Fulco *et al* (2017) 'Neuroendocrine Tumors of the Pancreas: Diagnostic Strategies', *International Journal of Current Advanced Research*, 06(11), pp. 7841-7850. DOI: http://dx.doi.org/10.24327/ijcar.2017.7841-7850.1240

\*\*\*\*\*