International Journal of Current Advanced Research

ISSN: O: 2319-6475, ISSN: P: 2319-6505, Impact Factor: 6.614 Available Online at www.journalijcar.org Volume 8; Issue 09 (E); September 2019; Page No.20052-20054 DOI: http://dx.doi.org/10.24327/ijcar.2019.3906.20054



IDIOPATHIC GINGIVAL ENLARGEMENT: A RARE CASE

Samit Javiya, Rohit Mohan, Ashok Bhansali, Mangesh Phadnaik, Ripunjay Tripathi and Meghna Nigam

Room Number 154, Department of Periodontology, Government Dental College, Aurangabad

ARTICLE INFO	A B S T R A C T
Antiola History	Idionathic gingival enlargement is a rare entity characterised by enlargement of all the 3

Article History:	idiopatilie glig
Received 10 th June, 2019 Received in revised form 2 nd July, 2019 Accepted 26 th July, 2019	parts of gingiv idiopathic enla
Published online 28 th September, 2019	

Idiopathic gingival enlargement is a rare entity characterised by enlargement of all the 3 parts of gingival with no obvious causative factors. In this report we present you a case of idiopathic enlargement without any specific association to any causative factors.

Key words:

Idiopathic gingival enlargement

Copyright©2019 Samit Javiya et al. This is an open access article distributed under the Creative Commons Attribution License, which permits unrestricted use, distribution, and reproduction in any medium, provided the original work is properly cited.

INTRODUCTION

Idiopathic gingival enlargement is a rare condition affecting the gingiva which has no definitive cause and is usually benign, asymptomatic, nonhemorrhagic and nonexudative proliferative lesion. [1][2]. It frequently presents itself as a generalized and irregular enlargement of the attached and marginalgingiva both in the facial and lingual aspects [3] [4]. A few genetic disorders or some drugs (immunosuppressants, anticonvulsants, and calciumchannel blockers) can lead to gingivalenlargement.[5] However, numerous nonfamilial examples of thiscondition are recognized and classified as idiopathic.

Other terms used to describe this condition are elephantiasis, idiopathic fibromatosis, gingivomatosis, and hereditary gingival fibromatosis [6]. It has a similar predilection in males and females. The most common effect related to gingival enlargement is malpositioning of teeth, diastemas, and prolonged retention of primary teeth. In cases of massive enlargement the teeth are completely submerged, and the enlargement projects into the oral vestibule resulting in facial disfigurement, difficulty in mastication, and speech . [7] [8] . Its cause is undetermined hence the term idiopathic, which usually develops at the time of eruption of permanent teeth. It usually occurs alone or as a part of syndrome which can be a autosomal dominant or recessive syndrome. [9] [10]

This case report highlights a nonsyndromic case of severe generalized idiopathic gingival enlargement

Corresponding author:* **Samit Javiya Room Number 154, Department of Periodontology, Government Dental College, Aurangabad

CASE REPORT

A 17yearold female patient reported to the Department of Periodontics in Government Dental College Nagpur with a chief complaint of enlarged gums in upper and lower arches. The enlargement was progressive in nature which caused difficulties in speech, mastication, and complete closure of lips, thereby leading to esthetic impairment. There was no associated medical history of epilepsy or any type of physical or mental disorder and general health of patient was good without any recent weight loss reported. Patient hadn't been on any medication before. None of her family members suffered from a similar condition. No symptoms of painwere present. The patient revealed that she had first noticed the swelling post eruption of her permanent teeth. The swelling slowly progressed and involved the gingiva in both the arches and attained the present size.

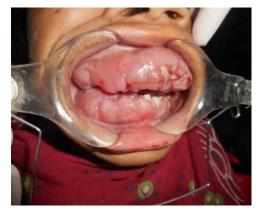

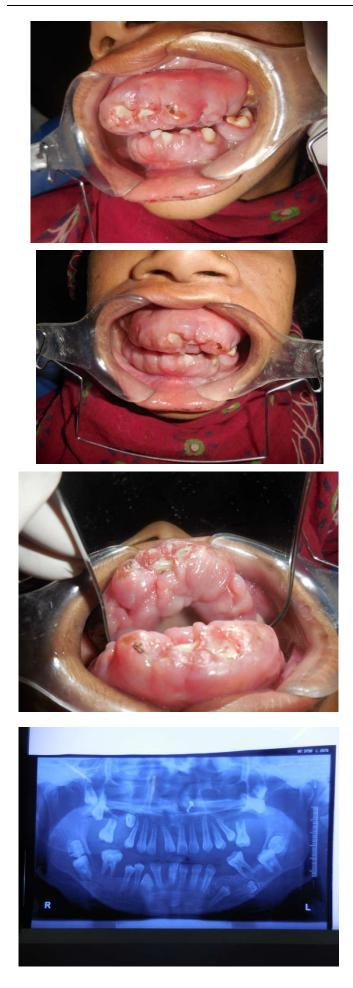



On examination, the patient had incompetent everted lips and a convex profile. Intraoral examination revealed poor oral hyegine and generalized severe gingival overgrowth involving both the maxillary and mandibular arches. It was a grade III (bokenhemp) as the enlargedgingiva totally or partially covered the crowns of permanent teeth with only the incisal and occlusal surfaces visible. The gingiva was pink in colour with firm, dense, and fibrous consistency. No bleeding and suppuration was noticed. Pseudopockets ranging from 7 mm to 10 mm were observed which had slight bleeding tendency. No tooth mobility was noticed. Malpositioning of teeth was noted. Orthopantomogram revealed no bone loss and a normal eruption of maxillary and mandibular central incisors lateral incisiors canines first premolars, mandibular right second premolar and first molars whereas second premolars in all other quadrants were impacted. 2nd& 3rd molarsof upper & lower arch were also impacted.

Hematological investigations were within normal limits.

DISCUSSION

Idiopathic gingival enlargement may be congenital or hereditary condition and may be aggravated by local factors. Gorlin and Cohen described the inheritance as autosomal dominant whereas later Singer and Goldblatt reported an autosomal recessive pattern of inheritance. In the present case, family history was negative and no other identifiable cause could be found out. [9] [11]

HGF mostly occurs as an isolated entity, but in some cases, it occurs as a manifestation of a syndrome such as Zimmermann-Laband syndrome which is characterised by ear, nose, bone and nail defects with hepatosplenomegaly or Rutherfurd syndrome displaying corneal dystrophy, mental retardation, impairment of dental eruption by radicular resorption in addition to gingival enlargementor Cross syndrome which is an autosomal recessive disorder characterized by gingival fibromatosis, microphthalmia, mental retardation, athetosis, and hypopigmentation or Ramon syndrome, an autosomal recessive disease, was originally characterized by gingival fibromatosis, cherubism, hypertrichosis, mental deficiency, epilepsy and stunted growth . Reports have even shown the association of hypothyroidism with gingival fibromatosis.[12] [13]We also tried to associate the present case with any syndrome as the patient had depressed nasal bridge, sparsed eyebrows but the association was insignificant but the patient's weight, height, and psychomotor development were considered to be within normal limits for her age. Hence, the case was diagnosed as a non syndromiccase of idiopathic gingival fibromatosis.

A dental practitioner should suspect a chance of malignancy in such patients in a gingival enlargement case. Gingival hyperplasia is sometimes the initial sign of leukemia.. Gingival hyperplasia is commonly seen with the AML subtypes: Acute monocytic leukemia (M5) (66.7%), acute myelomonocytic leukemia (M4) (18.5%), and acutemyelocytic leukemia (M1, M2) (3.7%). The gingiva Leukemic gingival enlargements occur in AML because gingival tissue supports continuous trafficking of myeloid cells and contains specialized post-capillary venules for egress of these cells into the tissues at the sites of gingivitis or periodontitis.[In the present case the hematological reports showed no abnormality in blood counts or bleeding and clotting times hence leukemia was ruled out.[14]

Based on the clinical findings, previous medical history, family history all of which were non contributory a diagnosis of idiopathic gingival enlargement was made in this case. The ortho pantomogram suggests that enlargement must have started when the patient was 11-12 years of age

CONCLUSION

The etiopathogenesis of Idiopathic gingival enlargement is up till now to be unwavering. The above report futhur highlights the need for more research focusing on the etiology of such cases.

References

- Ricardo D. Coletta and Edgard Graner J Periodontol 2006; 77:753-764. Hereditary Gingival Fibromatosis: A Systematic Review
- 2. Dr. Upendra Prasad and Dr. Praneeta Kamble, Idiopathic gingival enlargement: A case report, *International Journal of Applied Dental Sciences* 2018; 4(2): 14-18
- Rajesh T. Anegundi, MDS P. Sudha, MDS Ullal Anand Nayak, MDS Joby Peter. Idiopathic gingival fibromatosis: a case report, Hong Kong Dental Journal 2006;3:53-7
- K. Butchi .Babul Kalwa. Pavan kumar .B. R. Anuradha Nupur Arora, Hereditary gingival fibromatosis – a case report and management using a novel surgical technique, RSBO. 2011 Oct-Dec;8(4):453-8.
- RS Brown, PR Arany, Mechanism of drug-induced gingival overgrowth revisited: a unifying hypothesis, Oral Diseases (2014) doi: 10.1111/odi.12264
- Monal Yuwanati, Akash Akinwar1, Unilateral gingival fibromatosis, *European Journal of General Dentistry*; Vol 2: Issue 3: September-December 2013
- 7. Bien Lai, Joseph Muenzer, and Michael W. Roberts, Idiopathic Gingival Hyperplasia: A Case Report with a 17-Year Follow up, Case Reports in Dentistry, Volume 2011, Article ID 986237, 5 pages
- Arvind K. Shetty, Hardik J. Shah, Mallika A. Patil, and Komal N. Jhota, Idiopathic gingival enlargement and its management, *J Indian Soc Periodontol*. 2010 Oct-Dec; 14(4): 263-265.
- 9. Singer SL, Goldblatt J, Hallam LA, Winters JC. Hereditary gingival fibromatosis with a recessive mode of inheritance: Case reports. Aust Dent J 1993;38:427-432.
- 10. Baptista IP. Hereditary gingival fibromatosis: A case report. *J Clin Periodontol* 2002; 29:871-874.
- Gorlin R, Cohen M, Levi L. Syndromes of the Head and Neck, 3rd ed. New York: Oxford Press (Oxford Monographs on Medical Genetics); 1990:847-852.
- Mostafa Ibrahim, Maha Abouzaid, Mennat Mehrez, Heba Gamal El Din and Ghada El Kamah (2011). Genetic Disorders Associated with Gingival Enlargement, Gingival Diseases - Their Aetiology, Prevention and Treatment, Dr. Fotinos Panagakos (Ed.), ISBN: 978-953-307-376-7, InTech
- 13. Dhalkari Chandulal, 2 Indurkar Maya, 3 Wagatkar Jayshri, Syndromes associated with gingival enlargement, *International Journal of Advanced Research and Development*, Volume 1; Issue 8; August 2016; Page No. 01-05
- 14. Triveni M. Gowda, Raison Thomas, Shruthi M. Shanmukhappa, Garima Agarwal, Dhoom S. Mehta, Gingival enlargement as an early diagnostic indicator in therapy-related acute myeloid leukemia: A rare case report and review of literature. *Journal of* Indian Society of Periodontology - Vol 17, Issue 2, Mar-Apr 2013
