International Journal of Current Advanced Research

ISSN: O: 2319-6475, ISSN: P: 2319-6505, Impact Factor: 6.614 Available Online at www.journalijcar.org Volume 7; Issue 10(D); October 2018; Page No. 15952-15956 DOI: http://dx.doi.org/10.24327/ijcar.2018.15956.2926



COMPARISON OF HYSTEROSCOPY AND TRANSVAGINAL SONOGRAPHY IN THE DIAGNOSIS OF BENIGN UTERINE PATHOLOGIES

Nidhi Chandil., Rahul Manchanda and Richa Sharma

Comparison of Hysteroscopy and Transvaginal Sonography in the Diagnosis of Benign Uterine Pathologies

ARTICLE INFO	A B S T R A C T			
Article History: Received 10 th July, 2018 Received in revised form 2 nd August, 2018 Accepted 26 th September, 2018 Published online 28 th October, 2018	 Objective-To evaluate and compare the diagnostic accuracy of hysteroscopy and transvaginal sonography in patients with abnormal uterine bleeding, postmenopausal bleeding and infertility. Design-Prospective comparative study Setting-Endoscopic gynecology department of PSRI hospital, new delhi. Patients-On the basis of inclusion and exclusion criteria, 110 patients of abnormal uterine bleeding, post menopausal bleeding and infertility attending gynecology opd in our hospital were selected for study. Intervention-Transvaginal sonography and hysteroscopy both were performed on these patients with abnormal uterine bleeding, post menopausal bleeding, post menopausal bleeding and infertility. A biopsy was obtained from all patients during hysteroscopy. Main outcome measured - Sensitivity, specificity, positive predictive value, negative predictive value, accuracy of both diagnostic method were calculated and compared. Result-Hysteroscopy had higher sensitivity in diagnosing intrauterine pathologies like polyp, submucosal fibroid (0,1,2), intrauterine adhesions, and retained products of conceptions. Trans vaginal sonography had high sensitivity and positive predictive value in diagnosis of adenomyosis. Conclusion-Hysteroscopy is a better diagnostic tool for the diagnosis of endometrial polyp, submucosal, intramural fibroid (0,1,2,3), retained products of conception, intrauterine adhesions, septate uterus and bony chips inside the uterine cavity. Whereas intramural and subserosal fibroid (4,5,6,7) are best diagnosed with transvaginal sonography. Although adenomyosis is best visualized with 3D transvaginal sonography, hysteroscopic features also support the diagnosis. 			

Copyright©2018 Nidhi Chandil., Rahul Manchanda and Richa Sharma. This is an open access article distributed under the Creative Commons Attribution License, which permits unrestricted use, distribution, and reproduction in any medium, provided the original work is properly cited.

INTRODUCTION

Abnormal Uterine Bleeding (AUB) is a significant debilitating clinical condition and affects 14-25% of women of reproductive age and up to 50% of perimenopausal women.¹⁻³It may have a significant impact on women's personal, social, physical and quality of life with significant financial burden to the country's economy.⁴ FIGO classification of abnormal uterine bleeding comprises of heavy menstrual bleeding, light menstrual bleeding, frequent menstrual bleeding, intermentrual bleeding due to various structural (PALM) and non structural (COIEN) causes.^{5,6}Although TVU is a simple examination allowing clear visualization of most uterine conditions ⁷, several concerns have been raised regarding its accuracy ⁸⁻¹⁰.Hysteroscopy on the other hand, allows direct visualization and sampling of the uterine cavity and has an established diagnostic value for many uterine conditions¹¹⁻¹⁹

*Corresponding author: Nidhi Chandil

Comparison of Hysteroscopy and Transvaginal Sonography in the Diagnosis of Benign Uterine Pathologies

The aim of this study is to evaluate and compare the diagnostic accuracy of transvaginal sonography and hysteroscopy in detecting benign uterine pathologies in a large group of patients with wide range of menopausal status and symptomatology.

MATERIAL AND METHOD

Patients selection

Patients attended to our outpatient department with complain of abnormal uterine bleeding (heavy menstrual bleeding, light menstrual bleeding. frequent menstrual bleeding, intermenstrual bleeding), postmenopausal bleeding, abnormal vaginal discharge and infertility between april 2018 to september 2018 in department of endoscopic gynecology, Pushpawati Singhania Research Institute New Delhi, underwent both Transvaginal Ultrasonography and Hysteroscopy. Patients with AUB due to hormonal disorders, ovulatory dysfunction and coagulopathies were excluded from the study. Infertile women with hormonal disorder, ovarian dysfunction or male factor infertility were excluded from the study.On the basis of inclusion and exclusion criteria, 110 non gravid women of reproductive age, perimenopausal and postmenopausal age, were selected for this prospective study.

Transvaginal ultrasonography

A GE logiq E9 3D (GE Healthcare, Solingen, Germany) was used for ultrasound testing using the 7 MHz transvaginal transducer. TVS was performed in radiology department of Pushpawati Singhania Research Institute, New Delhi. The study was approved by the Institutional Review Board. A hyperechoic line in the middle of the uterus with a homogenous endometrial lining and distinct margins to the myometrium were considered as normal uterine cavity and endometrial lining, absence of a central hyperechoic line, the appearance of any hyperechoic or hypoechoic structure with or without well-defined margins were considered as abnormal. Uterine pathologiessuch as polyps and intrauterine adhesions are best visualized in secretory phase of menstrual cycle.

Intrauterine adhesions appear as anechogenic, irregular eccentric lines within the endometrium oras a focal narrowing of the endometrial thickness²⁰.

An adenomyomatous nodule may besuspected on TVS when there is an oval, hypoechogenic, or hyperechogenic, noncapsulated area in the myometrial thickness, without the posterior cone of shadow and the hyperechoicmargin (typical of uterine myomas), variable in diameter moreover, small cystic spaces filled with blood, which are rarely >5 mm, may be present [21]. Generally, colourDopplersonography reveals rich vascularity, which does not circumscribethe lesion and presents an orthogonal orientation inrelation to the endometrium [22, 23].3D ultrasound signs of adenomyosis are based on the evaluation of the Junctional Zone (JZ) (i.e., the myometrial laver immediatelyunderlying inner the endometrium, composed of higher cellulardensity and a higher nuclear area compared to the outermyometrium) such as junctional zone hyperplasia, irregularity or interruption of junctional zone which normally appears as a hypoechoiczone around the endometrium [24,25].

Hysteroscopy

Hysteroscopy was performed on all patients irrespective of result of transvaginal ultrasonography by using 2.9 mm Bettocchi's Office Hysteroscope with 30 degree optic telescopes (StorzTelecam SL 11 camera with a light source of Xenon Nova, Germany) in gynecologic endoscopic unit of Pushpawati Singhania Research Institute, New Delhi. Normal saline was used as the distension media. Maximum intrauterine pressure of 100 mm Hg was allowed to distend the uterine cavity. Diagnostic endometrial sampling, resection with cold scisssor, polypectomy or adhesiolysis was performed on the same sitting of hysteroscopy and samples were sent for histopathological examination. Histopathology report was considered as gold standered. However, diagnostic hysteroscopy cannot establish adefinitive diagnosis of Adenomyosis, considering that its field of vision is restricted to the endometrial surface layer. The following aspects are generally indicative of the pathological condition:

- 1. Irregular endometrium with tiny openings seen on the endometrial surface.
- 2. Pronounced hypervascularization.
- 3. An endometrial "strawberry" pattern.

- 4. Fibrous cystic appearance of intrauterine lesions (following3-5 episodes of intramyometrialhaemorrhage).
- 5. Haemorrhagic cystic lesions assuming a dark blue orchocolate brown appearance.

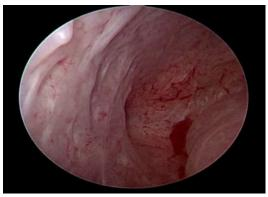

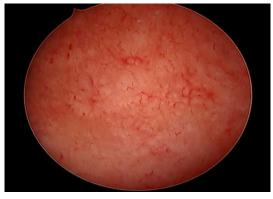

Fig 1 Irregular endometrium with hypervascularization (adenomyotic features on hysteroscopy)

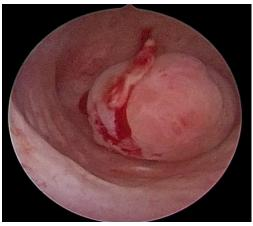

Fig 2 endometrial polyp (hysteroscopic view)

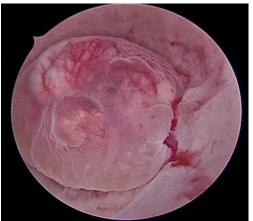

Fig 3 fibroid polyp (hysteroscopic view)

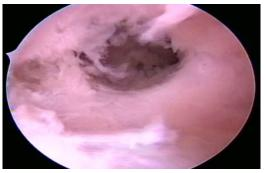

Fig 4 Asherman's syndrome (hysteroscopic view)

Statistical analysis

SPSS version 21 was used for statistical analysis. Diagnostic parameter including sensitivity, specificity, positive predictive value, negative predictive value and diagnostic accuracy of transvaginal sonography, hysteroscopy and combined method were calculated for diagnosis of benign uterine pathologies. A p value less than 0.05 was considered as an indication for statistical significance.

RESULT

Total 110 non gravid women were included in this study from april 2018 to September 2018. Mean age of the women was 42.6 yr among which 28% womens were nulliparous and 72% womens were multiparous. 76. 3 % women (84) came with complain of abnormal vaginal bleeding and post menopausal bleeding, while 23.6 % womens (26) were infertile. Transvaginal ultrasonography and hysteroscopy was performed on all patients.

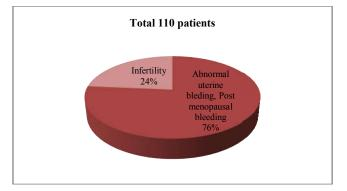

Out of 84 (76. 3%) women of AUB and post menopausal bleeding, polyp was present in 30 women, fibroid in 24 patients, adenomyosis in 16 patients, endometrial hyperplasia in 2 patients and retained product of conception were found in 12 patients.

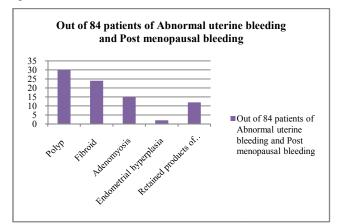

Out of 26 patients of infertility, 12 patients were identified as primary infertility and 14 patients were identified as secondary infertility. Fibroid(5 patients), intrauterine adhesions (4 patients) and septum(3 patients) were found as major uterine pathology in 12 patients of primary infertility, while in 14 patients of secondary infertility, intrauterine adhesion were diagnosed in 6 patients, septum in 2 patients, fibroid in 5 patients, bone piece in 1 patient.

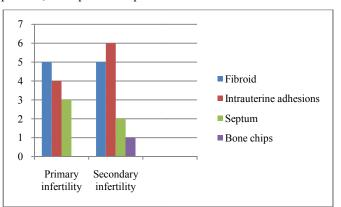

Total 30 cases of polyp were confirmedon histopathology report. Out of these 30 cases, only 20 patients were diagnosed on transvaginal sonography and 28 patients were diagnosed during hysteroscopy. Polypectomy was performed simultaneously in all patients diagnosed during hysteroscopy. Out of total 34 cases of fibroid confirmed on histopathology report, 23 cases were diagnosed as submucosal and intramural (0,1,2,3), while 11 were confirmed as intramural and subserosal (4,5,6,7). Resection of only submucosal and intramural fibroid (0,1,2) was done during hysteroscopy. Laparoscopic myomectomy was performed later in patients with intramural and subserosal fibroid, and sent for histopathology.

Out of total 12 case of retained product ofconception confirmed on histopathology, only 8 cases were diagnosed during transvaginal sonography while all 12 cases were diagnosed during hysteroscopy with simultaneous hysteroscopic removal of RPOC was done and sent for histopathology.

Adenomyosis was confirmed in 15 cases on histopathology. 14 cases were diagnosed by transvaginalsonography while adenomyotic features were diagnosed in 12 patients during hysteroscopy.

Intrauterine adhesions were diagnosed in 11 patients during hysteroscopy followed by adhesiolysis done in same sitting. Only 5 out of 11 patients was diagnosed during Transvaginal sonography.

Uterine pathogy	Histopathology	Ultrasonography	Hysteroscopy	
Endometrial polyp	30	20	28	
Sub mucosal and				
intramural Fibroid	23	20	22	
(0,1,2,3)				
Intramural and sub	11	10	3	
serosal fibroid (4,5,6,7)	11	10	5	
Retained products of	12	8	12	
conception	12	0		
Adenomyosis	15	14	12	
Intrauterine adhesions	11	5	11	
Septum		2	5	

2 cases of endometrial hyperplasia were detected on histopathology. Bone chip was found on hysteroscopy in 1 case of secondary infertility.

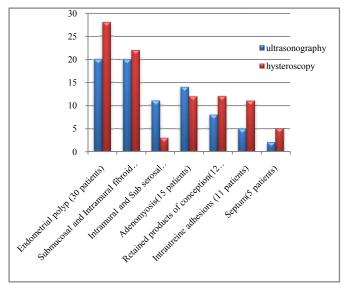

 Table 4 summarizes the sensitivity, specificity, positive

 predictive value and negative predictive value of transvaginal

 sonography and hysteroscopy in diagnosing 4 major benign

 uterine pathologies

Uterine pathology			sensitivity	specificity	PPV	NPV	Diagnostic accuracy
	TVS		56.67%	95.7	85	83.7	84%
Endometrial poly	hysteroscopy		86.67%	97.14	92.8	94.4	94%
	P value		S	NS			
	Submucosal	TVS	78.2%	97.4	90	93.7	93%
	and	Hysteroscopy	91.3%	98.7	95.4	97.4	97%
	intramural $(0,1,2,3)$	P value	s	NS			
Fibroid	Intramural	TVS	72.7	96.6	72.7	96.6	94%
	and	Hysteroscopy	18.1	75.8	66.6	90.7	90%
	subserosal (4,5,6,7)	P value	S	S			
Retained	TVS		58.3	98.8	87.5	94.5	94%
products of	Hysteroscopy		100	100	100	100	100%
conception	P value		s	NS			
Intrauterine adhesions	TVS		36.3	76.4	80	92.6	88%
	Hysteroscopy		100	100	100	100	100%
	P value		S	NS			
Septum	Т	'VS	40	66.7	68.2	90.2	87.3%
	Hysteroscopy		100	100	100	100	100
	P value		S	S			
Adenomyosis	TVS		80	97.7	85.7	94.5	94%
	Hysteroscopy		66.6	87.2	73.3	65.3	82%
	P value		NS	NS			

DISCUSSION

Although Transvaginal sonography is a non invasive excellent tool for diagnosing benign uterine pathologies presenting with abnormal uterine bleeding, post menopausal bleeding and infertility. Nonetheless, ultrasound does not allow for exact diagnosis, it is only a method which can indicate some abnormality in the uterine cavity or endometrium^{27,28,29}.

D. Vitner *et al*⁹ reported a sensitivity and specificity of transvaginal sonography and hysteroscopy for diagnosing endometrial polyps are as following 44.8%, 88.8% and 65.5%, 89.6% and for diagnosing uterine fibroid are as following 85.7%, 73.9% and 100%, 86.9%. Yela *et al*¹³ reported that ultrasound presented a 95.6% sensitivity and a 7.4 %specificity, whereas hysteroscopy showed a 95.7%sensitivity and 83% specificity for the diagnosis of intrauterine diseases. Mukhopadhayay *et al.*³⁰ found a high sensitivity (71.4%) and specificity (100.0%) for hysteroscopy for diagnosing polyps;

Similarly, Mathlouthi *et al.*³¹ and Yela *et al.*¹³ found diagnostic values in favor of hysteroscopy for the diagnosis of uterine pathologies.

Similarly, in our study hysteroscopy has higher sensitivity (86.67%) for diagnosing endometrial polyp in comparison to transvaginal sonography (56.67%). We observed that for the diagnosis of submucosal and intramural fibroid (0,1,2,3) hysteroscopy showed higher sensitivity (91.3%) as comparison to transvaginal sonography (78.2%) whereas no significant difference was found in specificity of two method. Transvaginal sonography had higher sensitivity (72.7%) for the diagnosis of intramural and subserosal fibroid (4,5,6,7).

We also observed hysteroscopy had 100% sensitivity, specificity and accuracy for diagnosing intrauterine adhesions, septum and retained products of conception whereas transvaginal sonography showed lower sensitivity.

In our study, for the diagnosis of adenomyosis TVS had higher sensitivity (80.3%) in comparison of hysteroscopy (66.6%).

CONCLUSION

Hysteroscopy is better diagnostic tool for the diagnosis of endometrial polyp, submucosal, intramural fibroid (0,1,2,3), retained products of conception, intrauterine adhesions, septate uterus and bony chips inside the uterine cavity. Whereas intramural and subserosal fibroid (4,5,6,7) are best diagnosed with transvaginal sonography. Although adenomyosis is best visualized with 3D transvaginal sonography, hysteroscopic features also support the diagnosis.

Disclosue of conflict of interest - None

References

- Fraser IS, Langham S, Uhl-Hochgraeber K. Healthrelated quality of life and economic burden of abnormal uterine bleeding. Expert Rev Obstet Gynecol. 2009; 4:179-89.
- 2. Shapley M, Jordan K, Croft PR. An epidemiological survey of symptoms of menstrual loss in the community. *Br J Gen Pract*. 2004; 54:359-63.
- 3. Hoffman BL. Williams Gynecology. 2nd ed. p.a Mc Graw Hill; 2012:219-40.
- 4. NICE. Clinical Guideline 44; Heavy menstrual bleeding 2007. National Institute for Health and Clinical Excellence (NICE); Available at http://www.nice.org.uk/nicemedia/pdf/CG44FullGuideli ne.pdf.
- 5. Management of Abnormal Uterine Bleeding in Reproductive Period. Evidence-based Good Clinical Practice Recommendations for Indian women A Gynae Endocrine Society of India (GESI) initiative in collaboration with Endocrine Committee of Association of Obstetricians and Gynaecologists of Delhi.
- Munro MG, Critchley HO, Broder MS, Fraser IS, FIGO Working Group on Menstrual Disorders System. FIGO classification system (PALM-COEIN) for causes of abnormal uterine bleeding in nongravid women of reproductive age. *Int J Gynecol Obstet*. 2011; 113(1):3-13.
- Alfhaily F and Ewies AA. The first-line investigation of postmenopausal bleeding: transvaginal ultrasound scanning and endometrial biopsy may be enough. *Int J Gynecol Cancer* 2009; 19: 892-895.

- 8. Kasraeian M, Asadi N, Ghaffarpasand F and Karimi AA. Value of transvaginal ultrasonography in endometrial evaluation of non-bleeding postmenopausal women. Climacteric 2011; 14: 126-131.
- 9. Vitner D, Filmer S, Goldstein I, Khatib N and Weiner Z. A comparison between ultrasonography and hysteroscopy in the diagnosis of uterine pathology. *Eur J Obstet Gynecol Reprod Biol* 2013; 171: 143-145.
- 10. Dasgupta S, Sharma PP, Mukherjee A and Ghosh TK. Ultrasound assessment of endometrial cavity in perimenopausal women on oral progesterone for abnormal uterine bleeding: comparison of diagnostic accuracy of imaging with hysteroscopy-guided biopsy. J Obstet Gynaecol Res 2011; 37: 1575-1581.
- Pop-Trajkovic-Dinic S, Ljubic A, Kopitovic V, Antic V, Stamenovic S and Pjevic AT. The role of hysteroscopy in diagnosis and treatment of postmenopausal bleeding. Vojnosanit Pregl 2013; 70: 747-750.
- Soguktas S, Cogendez E, Kayatas SE, Asoglu MR, Selcuk S and Ertekin A. Comparison of saline infusion sonohysterography and hysteroscopy in diagnosis of premenopausal women with abnormal uterine bleeding. *Eur J Obstet Gynecol Reprod Biol* 2012; 161: 66-70.
- 13. Yela DA, Ravacci SH, Monteiro IM, Pereira KC and Gabiatti JR. [Comparative study of transvaginal sonography and outpatient hysteroscopy for detection of pathologic endometrial lesions in postmenopausal women]. Rev Assoc Med Bras 2009; 55: 553-556.
- 14. De Wit AC, Vleugels MP and de Kruif JH. Diagnostic hysteroscopy: a valuable diagnostic tool in the diagnosis of structural intra-cavital pathology and endometrial hyperplasia or carcinoma? Six years of experience with non-clinical diagnostic hysteroscopy. *Eur J Obstet Gynecol Reprod Biol* 2003; 110: 79-82.
- 15. Elfayomy AK, Habib FA and Alkabalawy MA. Role of hysteroscopy in the detection of endometrial pathologies in women presenting with postmenopausal bleeding and thickened endometrium. Arch. Gynecol Obstet 2012; 285: 839-843.
- 16. Guruwadayarhalli B, Jones SE and Srinivasan V. Hysteroscopy in the diagnosis of postmenopausal bleeding. Menopause Int 2007; 13: 132-134.
- Liberis V, Tsikouras P, Christos Z, Ammari A,Dislian V, Koutlaki N, LiberisA and Maroulis G. The contribution of hysteroscopy to the detection malignancy in symptomatic postmenopausal women. Minim Invasive Ther Allied Technol 2010; 19: 83-93.
- Ribeiro CT, Rosa-E-Silva JC, Silva-de-Sá MF, Rosa-E-Silva AC, PoliNeto OB, Candido Dos Reis FJ, Nogueira AA. Hysteroscopy as a standard procedure for assessing endometrial lesions among postmenopausal women. Sao Paulo Med J 2007; 125: 338-342.
- 19. Spicer JM, Siebert I and Kruger TF. Postmenopausal bleeding: a diagnostic approach for both private and public sectors. Gynecol Obstet Invest 2006; 61: 174-178.

- 20. Amin TN., Saridogan E., Jurkovic D. 2015. Ultrasound and intrauterine adhesions: a novel structured approach to diagnosis and management. *Ultrasound Obstet Gynecol.*, 46:131.
- P. Slezak and K. G. Tillinger, "The incidence and clinical importance of hysterographic evidence of cavities in the uterinewall," *Radiology*, vol. 118, no. 3, pp. 581-586, 1976.
- 22. M. Dueholm, "Transvaginal ultrasound for diagnosis of adenomyosis:a review," *Best Practice and Research: Clinical Obstetrics and Gynaecology*, vol. 20, no. 4, pp. 569-582, 2006.
- R. F. Andreotti and A. C. Fleischer, "The sonographic diagnosis of adenomyosis," *Ultrasound Quarterly*, vol. 21, no. 3, pp. 167-170, 2005.
- 24. C. Exacoustos, L. Brienza, A. Di Giovanni *et al.*, "Adenomyosis: Three-dimensional sonographic findings of the junctional zoneand correlation with histology," *Ultrasound in Obstetrics and Gynecology*, vol. 37, no. 4, pp. 471-479, 2011.
- 25. M. K. Mehasseb, S. C. Bell, L. Brown, J. H. Pringle, and M.Habiba, "Phenotypic characterisation of the inner and outer myometrium in normal and adenomyotic uteri," *Gynecologic and Obstetric Investigation*, vol. 71, no. 4, pp. 217-224, 2011.
- 26. C. Nappi and A. Di SpiezioSardo, "Rare and difficulttointerprethysteroscopicfindings," in *State-of-the-Art Hysteroscopic Approaches to Pathologies of the Genital tract*, C. Nappiand A. Di SpiezioSardo, Eds., pp. 236-249, Endo-Press, Tuttlingen,2014.
- 27. Granberg S, Wikland M, Karlsson B, Norstrom A, Friberg LC. Endometrial thickness as measured by endovaginal ultrasonography for identifying endometrial abnormality. *Am J Obstet Gynecol.* 1991; 164:47-52.
- 28. Smith P, Bakos O, Heimer G, Ulmsten U. Transvaginal ultrasound for identifying endometrial abnormality. Acta Obstet Gynecol Scand. 1991; 70:591-4.
- 29. Gumus II, Keskin EA, Kiliç E, Aker A, Kalalr H, Turhan NO. Diagnostic value of hysteroscopy end hysterosonography in endometrial abnormalities in asymptomatic postmenopausal women. Arch Gynecol Obstet. 2008;278:241-4
- 30. Mukhopadhayay S, Bhattacharyya SK, Ganguly RP, Patra KK, Bhattacharya N and Barman SC. Comparative evaluation of perimenopausal abnormal uterine bleeding by transvaginal sonography, hysteroscopy and endometrial biopsy. J Indian Med Assoc 2007; 105: 624, 626, 628 passim.
- Mathlouthi N, Slimani O, Ferchichi A, Ben Temime R, Makhlouf T, Attia L and Chachia A. [Postmenopausal bleeding. Comparison between ultrasonography, hysteroscopy and histology results]. Tunis Med 2013; 91: 99-103.

How to cite this article:

Nidhi Chandil., Rahul Manchanda and Richa Sharma (2018) 'Comparison of Hysteroscopy and Transvaginal Sonography in the Diagnosis of Benign Uterine Pathologies', *International Journal of Current Advanced Research*, 07(10), pp. 15952-15956. DOI: http://dx.doi.org/10.24327/ijcar.2018.15956.2926